

# A rare case of chronic benign tracheo-oesophageal fistula, with *Candida albicans* cultured from a pleural effusion

<sup>1</sup>P Stride, <sup>2</sup>M Stare, <sup>2</sup>L Kelly, <sup>3</sup>R Horvath, <sup>4</sup>T Wood, <sup>5</sup>C Alexander

<sup>1</sup>Academic Head; <sup>2</sup>Medical Registrars; <sup>4</sup>Consultant Radiologist; <sup>5</sup>GMC3 Student, University of Queensland School of Medicine, Redcliffe Hospital, Queensland, Australia; <sup>3</sup>Infectious Diseases Physician, Prince Charles Hospital, Brisbane, Queensland

**ABSTRACT** We present a case of chronic benign tracheo-oesophageal fistula in an immunologically competent elderly female, cured with a period of nasogastric feeding.

**KEYWORDS** Benign chronic tracheo-oesophageal fistula, pleural effusion, *Candida albicans*

**DECLARATION OF INTERESTS** Dr Stride has received payment as a speaker for pharmaceutical companies Amgen, Sanofi and MSD.

**Correspondence to P Stride**  
University of Queensland School  
of Medicine, Redcliffe Hospital,  
Redcliffe, Queensland, Australia

tel. 061 07 325 67980  
e-mail [pjostride@gmail.com](mailto:pjostride@gmail.com)

Tracheo-oesophageal fistulas are most frequently found in paediatrics as a congenital abnormality. In adults it is usually an acute problem associated with malignant disease or trauma which may be external or post-procedural. We describe a chronic case in an elderly patient in the absence of trauma or malignant disease.

## CASE REPORT

An 88-year-old woman was admitted with a two-week history of a productive cough expectorating yellow sputum. She had also experienced swallowing difficulties for a year, with coughing episodes after ingesting solids and liquids. Past history included atrial fibrillation, cervical spondylosis, asthma, Parkinson's disease and hypothyroidism. On admission, the patient was on the following medication: thyroxine 100 µg, digoxin 125 µg, levodopa 250 mg plus carbidopa 25 mg (sinemet 25/250) three times a day, celecoxib 200 mg as needed and salbutamol metered aerosol 100 µg also as required. She had a history of a prolapse repair, hysterectomy and dental surgery, but her last general anaesthetic with intubation was at least thirty years previously. She said that she had never been treated for osteoporosis or taken oral bisphosphonates. On examination the patient appeared cachectic but was mentally alert. Abnormal observations included her weight of 35 kg, her body mass index (BMI) of 14, a heart rate of 88 beats per minute in atrial fibrillation and a temperature of 37.2° C. Chest auscultation detected bilateral basal crepitations. Straw coloured fluid (640 ml) was aspirated from a left basal pleural effusion.

## INVESTIGATIONS

Initial pathology results were as follows: haemoglobin 107 g/L, white blood cell count 5,400/µL. The only abnormalities in a standard biochemical profile were

urea 10.3 mmol/L (reference range [RR] 2.9–8.2), and albumin 30 g/L (RR35–50). C-reactive protein was raised at 77 mg/L.

A chest X-ray (Figures 1A and B) revealed a moderate sized left-sided pleural effusion, with left basal atelectasis. The film also showed some right upper zone pleural scarring, diffuse increased interstitial markings, vascular plethora and cardiomegaly suggestive of superimposed cardiac failure. Computerised tomography (Figures 2A and B) of the chest revealed a fistula linking the trachea and the oesophagus.

Analysis of pleural aspirate revealed the following abnormalities: protein 14 g/L, glucose 5.4 g/L, LDH 100 IU/L, albumin <5g/L. Microscopy detected scant leucocytes and gram positive cocci, yeast 1+, unsuitable for cell count. Culture: *Escherichia coli* 2+, *Candida albicans* 2+, *Enterococcus* 2+, *Staphylococcus aureus* 2+, *Pseudomonas sp* 2+ and *Klebsiella pneumoniae* 2+. Upper gastroesophageal endoscopy revealed a benign-appearing small fistula 22 cm from the mouth, with no evidence of malignant disease.

## TREATMENT

Following the identification of a tracheo-oesophageal fistula (TOF), the patient was treated with fluconazole 200 mg daily plus piperacillin 4 gm, tazobactam 0.5 gm three times a day and underwent re-feeding with a nasogastric tube. Blood biochemistry was monitored daily, with a focus on the glucose, phosphate, potassium and magnesium measurements. Appropriate replacement therapy to prevent re-feeding syndrome was also provided.

Following discussions with thoracic, surgical and gastroenterology teams, it was decided to treat her with an oesophageal stent rather than surgery due to her age and frailty, and observe progress. After three weeks of



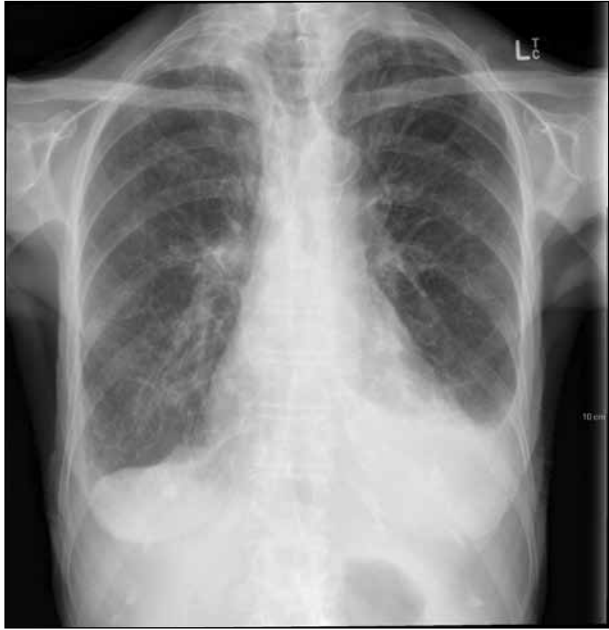

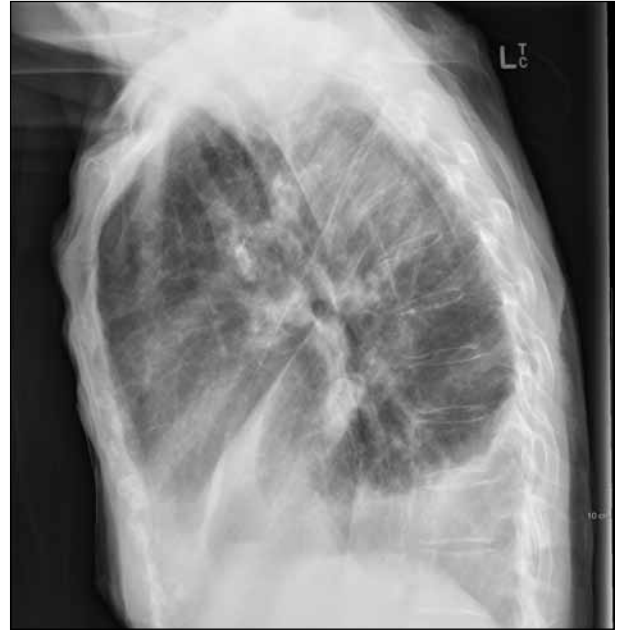

**FIGURES 1A AND B** Posterior/anterior and lateral chest X-rays showing a pleural effusion.

oesophageal bypass with nasogastric feeding, repeat oesophagoscopy and barium swallow showed no evidence of the TOF. Resolution of the fistula with nasogastric tube bypass was successful and normal feeding was recommenced without problem.

## DISCUSSION

Our patient had the rare problem of a chronic idiopathic benign TOF with *Candida albicans* cultured from a pleural effusion. Uncontrollable coughing after fluid ingestion is characteristic of a TOF (also known as Ono's sign). *Candida* infection of the mucosal surfaces is an unpleasant

though rarely serious condition. Systemic *Candida* infection in the blood or internal body fluids is a much more serious problem often associated with severe disease or an underlying cause. Labelle<sup>1</sup> and Shorr<sup>2</sup> reviewed separate series of 738 and 245 patients with *Candida* bloodstream infection and found mortality rates of 29.4% and 28.3%, respectively. *Candida* infection in addition to all the other microorganisms grown in our case strongly suggested an intestinal fistula.

Diddee<sup>3</sup> reviewed the problem of acquired TOF in adults and found that 50% are due to malignant disease, and nearly all the remainder are due either to external trauma, internal trauma (usually iatrogenic such as



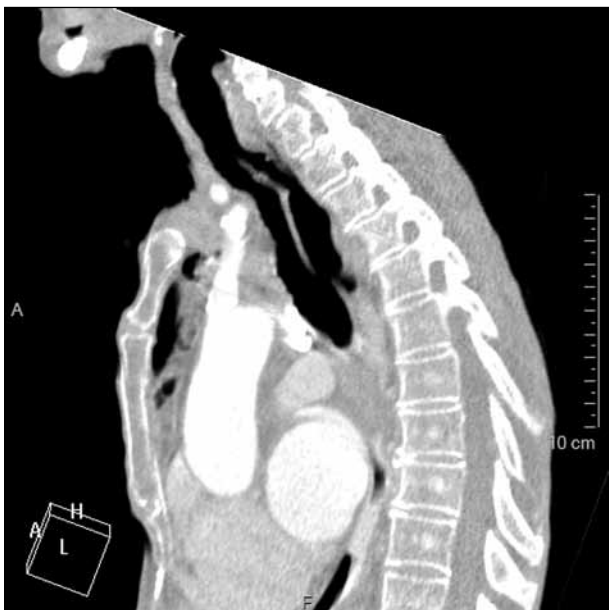

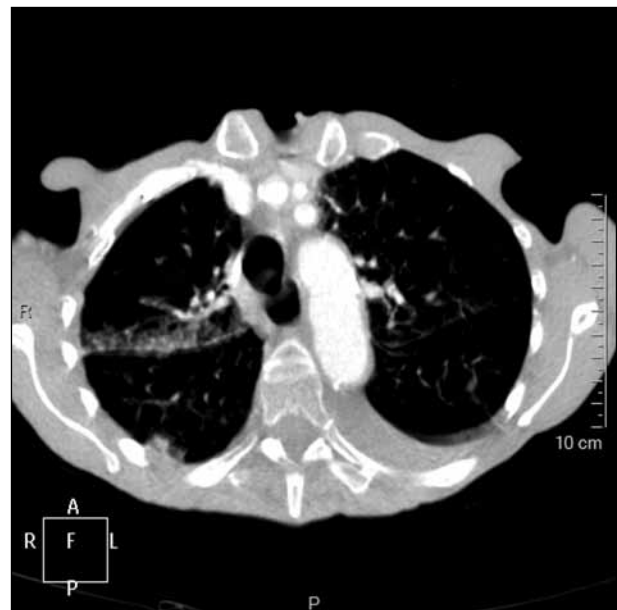

**FIGURES 2A AND B** Computed tomography scans of the thorax, showing a tracheo-oesophageal fistula.

surgery), intubation and endoscopy, or due to the ingestion of corrosive fluids or button-type batteries. Surgical closure if possible is recommended, but extremely careful isolation and protection of the airway is required.

Darbari<sup>4</sup> described seven patients with a non-malignant TOF. One was a child with a delayed presentation of a congenital malformation and six were due to trauma, three from ingested objects or substances, one to external trauma and two following severe vomiting.

Alkrinawi<sup>5</sup> described 105 cases of children with pleural effusions, only one of whom had *Candida* cultured from the pleural aspirate. Ko<sup>6</sup> reviewed 67 cases of fungal empyema detected over an eight-year period in Taiwan. Of the 73 fungal isolates in these patients, 47 (64%) were *Candida* species (28 with *C albicans*, 13 with *C tropicalis*, six with other species); 90% of these patients had underlying disease, 84% acquired the fungal isolates in the intensive care unit, 79% had impaired immunity, particularly those with cancer, diabetes, cirrhosis and on prolonged steroid therapy; and 60% were on a course of broad spectrum antibiotics. Overall mortality was 73%. Fungal pulmonary infection is more commonly a parenchymal problem; Chen<sup>7</sup> found fungal isolates in a pleural effusion in sixteen of 140 patients from the same group in Taiwan with pulmonary fungal infection.

## CONCLUSION

In summary, the occurrence of a non-malignant chronic idiopathic TOF present for perhaps a year in an elderly but otherwise immunologically intact patient, with an associated *Candida albicans* infected pleural effusion and cured with tracheal isolation, oesophageal bypass and nasogastric tube feeding, is a most rare occurrence. The detection of *Candida albicans* and a mixed, predominantly gram negative flora in the chest should alert physicians to the possibility of an enteric fistula.

## Postscript

Four months after the original admission the patient was readmitted with pneumonia. A repeat computerised tomogram of the chest revealed that the fistula had reopened. The patient, an independent, frail woman, in full possession of her mental faculties and not depressed, refused treatment with a nasogastric tube or a percutaneous endoscopic gastrostomy feeding tube. She deteriorated, was transferred to palliative care and died. An autopsy was not performed. The outcome was finally unsuccessful and suggests that a considerably longer period of oesophageal bypass is the preferred treatment.

## REFERENCES

- 1 Labelle AJ, Micek ST, Roubinian N et al. Treatment-related risk factors for hospital mortality in *Candida* bloodstream infections. *Crit Care Med* 2008; 36:2967–72. <http://dx.doi.org/10.1097/CCM.0b013e31818b3477>
- 2 Shorr AF, Gupta V, Sun X et al. Burden of early-onset candidemia: analysis of culture-positive bloodstream infections from a large US database. *Crit Care Med* 2009; 37:2519–26. <http://dx.doi.org/10.1097/CCM.0b013e3181a0f95d>
- 3 Didee R, Shaw I. Acquired tracheo-oesophageal fistula in adults. *Contin Educ Anaesth, Crit Care Pain* 2006; 6:105–8. <http://dx.doi.org/10.1093/bjaceaccp/mkl019>
- 4 Darbari A, Suryavanshi A, Tandon S et al. Non malignant tracheo-oesophageal fistula: our experience. *Ind J Thorac Cardiovasc Surg* 2005; 21: 272–6. <http://dx.doi.org/10.1007/s12055-005-0005-7>
- 5 Alkrinawi S, Chernick V. Pleural fluid in hospitalised paediatric patients. *Clin Paediatr (Phila)* 1996; 35:5–9. <http://dx.doi.org/10.1177/000992289603500102>
- 6 Ko SC, Chen KY, Hsueh PR et al. Fungal empyema thoracis: an emerging clinical entity. *Chest* 2000; 117:1672–8. <http://dx.doi.org/10.1378/chest.117.6.1672>
- 7 Chen KY, Ko SC, Hsueh PR et al. Pulmonary fungal infection: emphasis on microbiological spectra, patient outcome, and prognostic factors. *Chest* 2001; 120:177–84. <http://dx.doi.org/10.1378/chest.120.1.177>